ROLE OF INTRAVENOUS LIPID EMULSION ON CARDIOVASCULAR TOXICITY INDUCED BY COMBINED AMITRIPTYLINE AND CITALOPRAM OVERDOSES IN ADULT MALE ALBINO RATS

Eman El-Sayed Hassan Khayal,¹ Arwa A. El-Sheikh¹ and Ahmad Al-Sayed Ahmad²

¹Forensic Medicine and Clinical Toxicology Department, Faculty of Medicine, Zagazig University, Egypt. ²Physiology Department, Faculty of Medicine, Zagazig University, Egypt

ABSTRACT

Toxicity from antidepressant agents is considered a common phenomenon. The aim of this study was to estimate the role of intravenous lipid emulsion (ILE) as compared to sodium bicarbonate (Na bicarbonate) as a main line or as an adjunctive therapy for treatment of cardiovascular toxicity induced by concurrent single oral administration of amitriptyline and citalopram in rats. The intoxicated rats were equally divided into three groups. Group1 received a bolus dose of 2mEq/kg Na bicarbonate then by infusion of 0.25ml/kg/min. Group 2 received a bolus dose of 1.5ml /kg of 20% ILE followed by infusion of 0.25 ml/kg/min and increased stepwise to 12.4 ml/kg. Group 3 received Na bicarbonate + ILE by the same pattern and doses. All therapies were injected for 60 min. Mean arterial blood pressure (MAP), heart rate (HR) and electrocardiogram for QRS duration were assessed across all intervals with comparison of pH recordings before and after therapies. The results showed significant improvement of MAP and QRS prolongation after the iv bolus dose, along infusion period and even after 10 min of the follow up. HR was not changed in all groups while pH showed significant improvement after the end of therapies administration in all groups. No significant differences were found between Na bicarbonate and ILE groups while there was a highly significant improvement in Na bicarbonate + ILE group as compared to the other groups. In conclusion, ILE can be used alone or as an adjunctive therapy with Na bicarbonate which is preferred to reverse the cardiovascular toxicity induced by combined antidepressant agents in adult rats.

Keywords: Intravenous lipid emulsion, sodium bicarbonate, amitriptyline, citalopram, cardiovascular, toxicity

INTRODUCTION

Major depression is a common debilitating disorder affecting 10%-15% of the population per year (Ward and Irazoqui, 2010). Drug therapy combination is considered a type of treatment that many psychiatrists have been increasingly utilizing during the Selective serotonin past decade. reuptake inhibitors (SSRI) usuallv combined with tricyclic antidepressants treatment of (TCA) for major depression (Al-Harbi, 2012).

Due to increased risk of suicidal attempts in young adults 18 to 24 years of age by antidepressant medications, the Food and Drug Administration (FDA) ordered all antidepressant medications to carry an expanded black-box warning (American Association of Suicidology, 2014).

Despite of presence of newer antidepressant agents with low toxicity profiles, TCA ingestion is still high and continue to be a leading cause of death. Amitriptyline (AMT) is tertiary amines, lipophilic TCA, with sedative effects. The fatalities of AMT have increased because of the low level of toxic and fatal concentrations that cause fatal dysrhythrmia (**Baeck et al., 2000**).

The toxic effects of AMT are mainly inhibition due to of norepinephrine reuptake at nerve terminals, direct α adrenergic block, membrane stabilizing or quinidine-like myocardium the effect on and anticholinergic action. These actions are leading causes to cardiovascular and anti-cholinergic effects effects (Kerr et al., 2001).

The cardiovascular toxicity is a leading cause of morbidity and occasional mortality in amitriptyline over dose intoxicated patients. The commonest feature is hypotension which is resulted from combination of reduced myocardial contractility and decreased systemic vascular resistance and is considered the most difficult sign to treat. Another characteristic feature is arrhythmias that result from atrioventricular conduction delays, blockade of cardiac sodium channels, which increases the duration of the cardiac action potential and refractory period (Kaplan et al., 2008)

Citalopram is a highly lipophilic, rapidly absorbed SSRI which is approved by the FDA in 1988 for the treatment of major depression and also it is widely prescribed worldwide (**Rocha et al., 2007**).

In general, SSRIs have been shown to be safer in overdose than TCA and the rate of suicide from antidepressant intoxication decreased after their introduction (**Muzyk et al., 2010**). However, citalopram is considered to have the most potential ability for cardiac and neurologic toxicity among the SSRI (**Tarabar et al., 2008**). Serotonin syndrome may also occur following its overdose (Grenha et al., 2013).

The currently available lines of treatment are decontamination, respiratory and circulatory support and Na bicarbonate as specific antidotal therapy. Refractory cases of circulatory collapse have responded to prolonged cardiopulmonary resuscitation (Citak et al., 2002).

The benefit of Na bicarbonate in cases of TCA overdose is probably due to both an increase in serum pH and extracellular sodium Alkalization favors the neutral form of the drug and reducing the amount of active cyclic antidepressants. The high sodium load increases the electrochemical gradient membranes. cardiac cell across attenuating the potentially TCAinduced blockade of sodium channels. Citalopram may produce similar ECG and clinical manifestations with favorable response similarly to administered IV sodium bicarbonate (Mirrakhimov et al., 2017).

During the last two decades, intravenous lipid emulsion (ILE) or lipid rescue has been developed to treat many poisonings (**Jamaty et al., 2010**).

The first human ILE use for overdose/poisoning was reported in 2006 in the management of acute local anesthetic toxicity (Ciechanowicz and Patil, 2012), especially in restoring cardiac and hemodynamic stability. Since then, several studies evaluating the efficacy of lipid emulsions in treating toxicity from different fatsoluble drugs and xenobiotic such as calcium channel blockers (Tebbutt et al., 2006), beta blockers (Rothschild et al., 2010), organophosphates (Moshiri et al., 2013), antipsychotics (Moshiri et al., 2014) and cocaine (Arora et al., 2013) had been done.

As amitriptyline and citalopram are most common combined therapeutics used in treatment of depression and known as lipophilic drugs. Therefore, the aim of our study is to evaluate the role of intravenous lipid emulsion as the main line of treatment compared to Na bicarbonate or as an adjunctive treatment with it for treatment of cardiovascular toxicity induced by administration of these combined drugs in adult albino rats.

MATERIAL & METHODS Drugs

Amitriptyline (AMT) 50 mg (rounded white color tablets), citalopram hydrobromide 40 mg (oval. biconvex, white color, film coated tablets) were purchased from Egyptian company for drug trading (EGYDRUG), Zagazig, Egypt. Tablets were dissolved in distilled water that prepared into two separated solution sets. Each animal received 1 ml from each solution set.

Sodium bicarbonate (Na bicarbonate) 8.4% vial (50 ml for intravenous injection, pharmaceutical solutions industry, Jeddah, Saudi Arabia) was purchased from local drugstore, Zagazig, Egypt.

Intravenous lipid emulsion (ILE) (Smoflipid 20%, pH: 8, osmolality: 380 mosm/kg H2O, Fresenius Kabi Austria Gmbh, Graz, Austria) was obtained from the Egyptian group for import and export, Egypt. The lipid solution contained 60 gram refined soya –bean oil, 60 gram triglyceride, 50 gram refined olive oil, 30 gram fish oil, 163-225mg α tocopherol, 25gram anhydrous glycerol, 12 gram egg lecithin, 0.3 gram sodium oleate and water.

Experimental animals

Twenty one male adult albino rats (weight 300-330 g) were obtained from

the Animal House of the Faculty of Medicine, Zagazig University, Egypt. The animals were maintained on rat chow and water ad libitum in the Breeding Animal House of the Faculty Medicine, Zagazig University, of Egypt. The animals were housed in filter-top plastic cages at a temperature-(25 °C) with a 12 hour light-dark cycle. All ethically approved conditions used for animal housing & handling were considered. All rats received human care in compliance with the guidelines of Medical Research the Ethics Committee of Zagazig University and met with those acquired by applicable international laws and regulations (Institute of Laboratory Animal Resources, 1996). The experiments on animals were performed in department of physiology, faculty of medicine Zagazig University, Egypt.

Experimental design

The overnight fasted animals were with urethane anesthetized (1200)intraperitoneally, mg/kg) the tracheostomy is performed using a small piece of tracheal intubation tube for spontaneous breathing. The cannulated esophagus was by nasogastric cannula (eight-Gauge) for administration of AMT and citalopram. common carotid The right artery with polyethylene tube cannulated (with an internal diameter (ID) of 0.5 mm and an outer diameter (OD) of 0.9 mm PE50) provided with a 26 Gauge \times 1/2 inch needle containing heparinized saline (0.5 IU/ml) for blood pressure measurement, electrocardiogram recording and blood sampling (for detection of arterial pH). The left external jugular vein and left femoral vein were cannulated with polyethylene tube (with an internal diameter (ID) of 0.5 and 0.7 mm and an outer diameter (OD) of 0.9 and 1.2 mm PE50, PE60,

respectively) both were provided with a 26 Gauge \times 1/2 inch needle for Na bicarbonate and/or ILE administration, respectively. The body temperature was kept around 37°C by using desk lamp during the work.

Each animal left for stabilization for 15 min after cannulation then the baseline measurements of the experiment were recorded. All animals received single oral dose of 20mg/kg of AMT (Baeck et al., 2000) concurrently with 100 mg/kgcitalopram of (Lullmann-Rauch and Nassberger, 1983), dissolved in distilled water nasogastric through cannula with continuous recording of hemodynamic parameters and ECG while arterial pH was recorded once the target MAP was reached and 10 min after termination of experiment.

After 20-30min, MAP recorded reduction by \leq 50 % indicating toxicity which was the target MPA, blood samples were taken and the intoxicated animals were treated by Na bicarbonate and/or ILE. The intoxicated animals were equally divided into three groups (seven rats/ group).

Group1 (Na bicarbonate):Once the target MAP was reached, the animals received Na bicarbonate in iv bolus dose of 2mEq/kg delivered during a 2-minute period (Harvey and Cave, 2007) then by iv infusion in a dose of 0.25ml/kg/min for 60 min.

Group 2 (ILE) :Once the target MAP was reached, the animals received the iv bolus of 1.5ml /kg of 20% ILE delivered during a 2-minute period followed by iv infusion of 0.25 ml / kg /min and increased stepwise to 12.4 ml/kg for 60 min (**Patocha et al., 2005; Harvey and Cave, 2007; Yurtlu et al., 2016).** The dosing regimen was adopted in line with the protocol of (**Varney et al., 2014**). Group3 (Na bicarbonate + ILE): Once the target MAP was reached, the animals received the iv bolus of 2mEq/kg of Na bicarbonate delivered during a 2-minute period then by iv infusion in a dose of 0.25ml/kg/min in left external jugular vein and iv bolus of 1.5ml /kg of 20% ILE delivered during a 2-minute period followed by IV infusion of 0.25 ml / kg /min and increased stepwise to 12.4 ml/kg for 60 min in the left femoral vein.

All animals were continuously observed and hemodynamic parameters were monitored during the whole time of experiment and for 10 minutes after termination of administration of therapies. No death was recorded during the experiment.

Hemodynamic assessments

Mean arterial pressure (MAP), heart rate (HR) and electrocardiogram (ECG) for QRS duration that represented the cardiovascular parameters, were recorded via pressure physiological transducer (MLT844 pressure transducer with clip-on BP domes (AD Instruments Pty Ltd, Australia). Acquisition system (Power Lab 4/20 Data Acquisition System, AD Instruments, Australia).

The baseline hemodynamic recordings were evaluated for each as (time 1). The target group recordings hemodynamic were evaluated for each group as (time 2). dose hemodynamic The bolus recordings of each therapy for each group were evaluated as (time 3) then every 10 minutes of infusion for MAP, HR and QRS recordings in each group were evaluated as follow: at 10 min as time 4, 20 min as time 5, 30 min as time 6, 40 min as time 7, 50 min as time 8 and 60 min as time 9. Finally the recordings were evaluated 10 min after termination of administration of all therapies for each group.

Arterial pH was recorded at time 1, time 2 and time 10 by blood gas analyzer. The experiment animals were killed by an intravenous bolus injection of 3 ml (300 mg/ml) pentobarbitone (Harvey and cave, 2007).

Statistical analysis:

Results were expressed as mean \pm standard deviation (SD). Two way repeated-measures ANOVA was used to evaluate the differences between variables where data were normal (Kolmogorov–Smirnov test).the assumptions of sphericity were violated (Mauchly's test) and the Greenhouse-Geisser correction was applied. Pairwise comparison for time, group and group versus time were evaluated. Bonferroni test was used to compare the difference between the experimental groups. Significance difference for all tests was set at P < 0.05 using SPSS software (v.16; SPSS).

RESULTS

The results of the present study revealed that, there were no statistically significant differences in the baseline values (time 1) of MAP, HR, QRS duration and pH between all studied groups (P > 0.05, figs 1-4) (table1).

Effects of combined single oral toxic dose of amitriptyline (AMT) and citalopram on MAP, HR, QRS and pH (time 2):

The combined antidepressant agents caused significant reduction of \leq 50 % MAP and pH values after 20-30 min of therapies administrations indicating target toxicity (time 2) in all groups (P \leq 0.001 and P \leq 0.05, respectively, figs 1,4) while HR showed significant increase in all groups (P \leq 0.05, Figure 2) and QRS duration showed significant prolongation in all studied groups (P \leq 0.001, fig 3) compared to the baseline values (table 1).

Effects of iv bolus administration of Na bicarbonate, ILE and both therapies (time 3):

Mean arterial pressure and QRS duration showed significant improvement after iv bolus administration of therapies in all groups (time 3) as compared to toxicity values ($P \le 0.001$).

There were no significant differences between Na bicarbonate and ILE groups in MAP measurements (58.2 ±1.6 mmHg, 59.2 ± 1.9 mmHg, P > 0.05, respectively) and QRS duration $(21.8 \pm 0.7 \text{ sec/min}, 22 \pm 0.8 \text{ sec/min},$ P > 0.05, respectively) (the same rate of while there was change), highly significant improvement of MAP measurement in Na bicarbonate + ILE group (60 \pm 1.3 mmHg, P \leq 0.001) and QRS duration (19.1 \pm 0.9 sec/min, P \leq 0.001) as compared to the other groups (figs1,3).

Heart rate showed no significant changes as compared to toxicity values in all studied groups (332 ± 17.5 beats/min, 331 ± 17.5 beats /min and 335 ± 8.5 beats/min P > 0.05) (fig 2).

Effects of iv infusion of Na bicarbonate, ILE and both therapies (time 4- time 9):

Mean arterial pressure results showed highly significant increase during iv infusion at 10 min to 60 min (time 4 to time 9) in gradual manner in all groups ($P \le 0.001$). MAP developed increment at 10 min of infusion (time 4) Na bicarbonate, ILE and in Na bicarbonate + ILE groups (59.6 ± 1.7) mmHg, 59.9 ± 1.8 mmHg and 62 ± 1.3 mmHg, respectively) reaching the maximum level at 60 min (time 9) in bicarbonate, Na Na ILE and bicarbonate +ILE (76.14 \pm 0.9 mmHg,

76.9 \pm 0.9 mmHg and 85.2 \pm 1.4 mmHg, respectively).

There were no significant differences between Na bicarbonate and ILE groups across all time intervals (P > 0.05) (the same rate of improvement), while there was highly significant increment of MAP in Na bicarbonate + ILE group across all time intervals as compared to toxicity values from one hand and the other groups from the other hand (P \leq 0.001) (fig 1).

duration results. ORS ORS prolongation showed highly significant reduction during iv infusion at 10 min to 60 min (time 4- time 9) in gradual manner in all groups as compared to toxicity values (P \leq 0.001). QRS duration recorded reduction at 10 min of infusion (time 4) in Na bicarbonate. ILE and Na bicarbonate +ILE groups(19.9 \pm 0.8 sec/min. 21.1 \pm 0.9 16.6±0.7sec/min. sec/min and respectively) reaching the maximum level of reduction at 60 min (time 9) in Na bicarbonate. ILE and Na bicarbonate +ILE groups (12.6 ± 0.1) sec/min, 11.8 \pm 0.2 sec/min and 11.6 \pm 0.1 sec/min, respectively).

were highly There significant differences between Na bicarbonate and ILE groups at time 4.5.6 and 7 (P <(0.001) then at time 8 and 9 the recorded statistical results no significant differences (P > 0.05)between both of two groups (the same rate of improvement). However, in Na bicarbonate + ILE group, there was highly significant differences as compared to toxicity values from one

hand and the other groups from the other hand (the best results of reduction of QRS duration that approximate the base line values was evaluated at 60 min (time 9) (P \leq 0.001) (fig 3).

Heart rate results showed no significant changes along iv infusion time intervals in all studied groups as compared to toxicity values (P > 0.05) and high significant changes as compared to baseline values (P \leq 0.001) (fig 2).

Follow up results after the end of administration of Na bicarbonate, ILE and both therapies (time 10):

Mean arterial pressure, HR and QRS duration results after the end of administration (time 10)showed no significant differences as compared to the results of time 9 (P > 0.05) and highly significant differences as compared to toxicity values (P \leq 0.001 table 1).

There no significant were differences between Na bicarbonate and after the end ILE groups of administration (time 10)(P > 0.05) (the same rate of change), while there was highly significant differences in Na bicarbonate + ILE group as compared to other groups ($P \le 0.001$, figs1,2 and 3, respectively).

pH results, showed highly significant differences after the end of administration of all therapies (time 10) as compared to toxicity values (time 2) in all studied groups ($P \le 0.001$ table 1). There was no significant differences in pH results among all studied groups at time 10 (P > 0.05, fig 4).

| | 1 | Solis at different time intervals between the studied groups. | | |
|---------------------|---------|---|-------------------|----------------------|
| Group | | Group 1 | Group 2 | Group 3 |
| | | Na bicarbonate | ILE | Na bicarbonate + ILE |
| Measurement | | mean ± SD | mean ± SD | mean ± SD |
| Mean arterial | Time 1 | 92 ± 0.97 | 91.4 ± 1.3 | 90.2 ± 1.5 |
| pressure | Time 2 | $*45.2 \pm 0.59$ | $*44.6\pm0.88$ | $*43.8 \pm 0.93$ |
| (mm/Hg) | Time 10 | $**76 \pm 0.9$ | $**77.8\pm0.8$ | **85 ± 1.3 |
| Heart rate | Time 1 | 311 ± 8.7 | 312 ± 7.6 | 314 ± 8.1 |
| (beat/ min) | Time 2 | $*330 \pm 18.9$ | $*331 \pm 17.7$ | $*332 \pm 12.5$ |
| | Time 10 | $*322 \pm 8.3$ | $*323 \pm 5.1$ | $*320 \pm 6$ |
| QRS duration | Time 1 | 12 ± 0.54 | 11.7 ± 0.53 | 11.5 ± 0.43 |
| (sec/min) | Time 2 | $*24.8 \pm 1.7$ | $*25.6 \pm 1.8$ | $*26.1 \pm 2.2$ |
| | Time 10 | $**12.6 \pm 0.12$ | $**11.8\pm0.3$ | $**11.3 \pm 0.12$ |
| pH | Time 1 | 7.38 ± 0.01 | 7.36 ± 0.02 | 7.37 ± 0.01 |
| | Time 2 | $*7.20\pm0.05$ | $*7.25\pm0.03$ | $*7.27 \pm 0.02$ |
| | Time 10 | $**7.35 \pm 0.01$ | $**7.33 \pm 0.02$ | $**7.34 \pm 0.01$ |

Table (1): Mean arterial pressure (MAP), Heart rate, QRS duration and pH measurements comparisons at different time intervals between the studied groups.

Results are expressed as mean ± SD (Number = 7 rats/group).

ILE: Intravenous lipid emulsion

Time 1: post-operative baseline measurement.

Time 2: target toxicity.

Time 10: 10 min after the end of all therapies administration.

* Significantly different compared to baseline values (p < 0.001).

****** Significantly different compared toxicity values (p < 0.001).

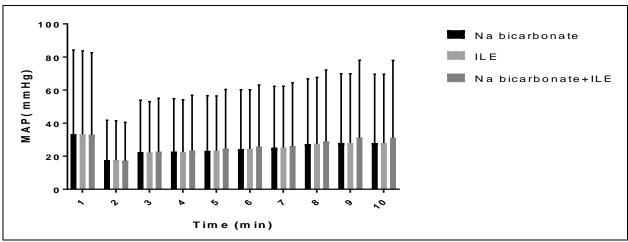

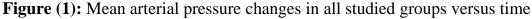

Results are expressed as mean ± SD (Number = 7 rats/group). ILE: Intravenous lipid emulsion.

Time 1: post operative baseline measurement. Time 2: target toxicity recordings. Time 3:The bolus dose recordings. Time 4:10 min post infusion recordings. Time 5: 20 min post infusion recordings. Time 6: 30 min post infusion recordings. Time 7:40 min post infusion recordings. Time 8:50 min post infusion recordings. Time 9: 60 min post infusion recordings. Time 10: 10 min after the end of all therapies administration.

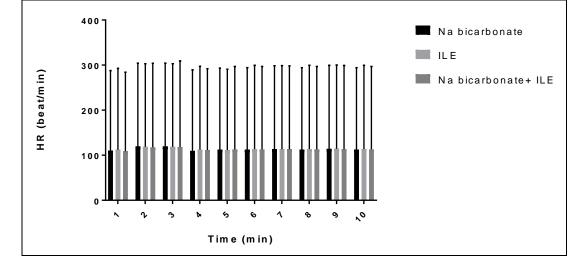

Figure (2): Heart rate changes in all studied groups versus time

Results are expressed as mean ± SD (Number = 7 rats/group). ILE: Intravenous lipid emulsion.

Time 1: post operative baseline measurement. Time 2: target toxicity recordings. Time 3:The bolus dose recordings. Time 4:10 min post infusion recordings.
Time 5: 20 min post infusion recordings. Time 6: 30 min post infusion recordings. Time 7:40 min post infusion recordings. Time 8:50 min post infusion recordings.
Time 9: 60 min post infusion recordings. Time 10: 10 min after the end of all therapies administration.

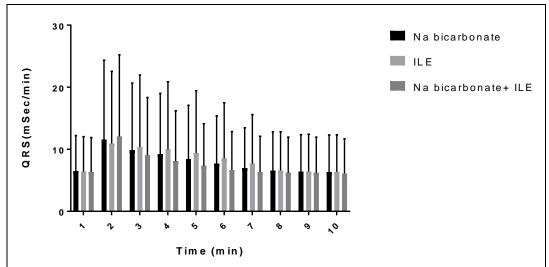

Figure (3): QRS duration changes in all studied groups versus time

Results are expressed as mean ± SD (Number = 7 rats/group). ILE: Intravenous lipid emulsion.

Time 1: post operative baseline measurement. Time 2: target toxicity recordings. Time 3:The bolus dose recordings. Time 4:10 min post infusion recordings.
Time 5: 20 min post infusion recordings. Time 6: 30 min post infusion recordings. Time 7:40 min post infusion recordings. Time 8:50 min post infusion recordings.
Time 9: 60 min post infusion recordings. Time 10: 10 min after the end of all therapies administration.

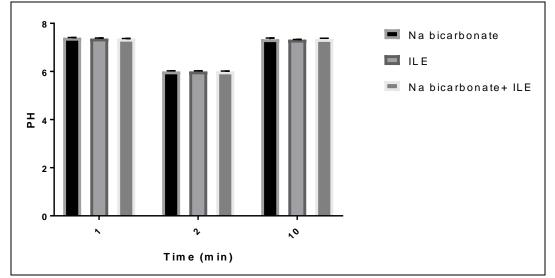

Figure (4): pH changes in all studied groups versus time

Results are expressed as mean ± SD (Number = 7 rats/group). ILE: Intravenous lipid emulsion. Time 1: post operative baseline measurement. Time 2: target toxicity. Time 10: 10 min after the end of all therapies administration.

DISCUSSION

Overdoses toxicity of therapeutics antidepressant agents in especially patients with depressive disorders are considered a major problem in our country. Overdoses poisoning by combined therapeutics is another phenomena. Besides presence of new trend as ILE in treatment of such toxicological cases. All these circumstances encouraged us for this work.

Intravenous lipid emulsion (ILE) is an emulsion of soybean oil, egg phospholipids and glycerin. It gives essential fatty acids such as linoleic acid, omega-6 fatty acid, alphalinolenic acid (ALA) and omega-3 fatty acid. It was approved for human use since 1962 (Foxall et al., 2007). Now, ILE is considered as a novel method for treating drug toxicity especially lipophilic toxins (Agarwala et al., 2014).

Amitriptyline and citalopram are lipophilic drugs, with a large volume of **Egypt J. Forensic Sci. Appli. Toxicol** distribution (Baldessarini, 2006; Rocha et al., 2007). They are combined for treating patients with major depression (Rampello et al., 2004).

The results of the present study showed significant improvement in MAP and QRS duration after iv bolus administration of therapies in all studied groups with no significant differences between Na bicarbonate and ILE groups, while there were highly significant improvements in Na bicarbonate + ILE group as compared to the other groups.

During and after the end of iv infusion of the therapies, MAP and QRS duration showed highly significant improvement in all groups that appeared in gradual manner with no significant differences between Na bicarbonate and ILE groups across all time intervals, while there were highly significant improvements of MAP and QRS duration in Na bicarbonate + ILE infusion group across all time intervals as compared to toxicity values and the other improving groups.

Follow up for 10 min after the end of therapies administration, results for MAP and QRS duration showed no significant differences in all studied groups as compared to the results of ending therapies infusion time and also high significant differences as compared to toxicity values.

No significant differences were observed between both of Na bicarbonate and ILE groups, while were highly significant there differences in Na bicarbonate + ILE group as compared to other groups. The results of pH showed highly significant differences as compared to toxicity values in all studied groups.

There were no animal studies conducted for the efficiency of ILE on mixed amitriptyline and citalopram overdoses, however, there were animal studies evaluated the role of ILE in the treatment of TCA toxicity. **Harvey and Cave (2007); Harvey et al. (2009)** in their studies about the effect of ILE on clomipramine toxicity as an example of TCA in rats and rabbits respectively, showed an improvement of hypotension and increased animals survival.

comparison In with sodium bicarbonates, the ILE administration in animals studies showed reduction in the mortality and increased the median survival better than sodium bicarbonates (Harvey and Cave, 2014).

Bania and Chu (2006) founded that ILE had been a superior treatment over both saline and sodium bicarbonate in improving MAP after administration of amitriptyline in rats.

However, other studies founded that ILE sequesters AMT in plasma, but had no significant effect on hemodynamic parameters(**Litonius et**

Egypt J. Forensic Sci. Appli. Toxicol

al., 2012; Heinonen, 2016). In other rodent model of oral administered AMT, the survival was significantly lower with ILE treatment and blood AMT concentration was higher with ILE treatment(Perichon et al., 2013).

In a swine model of intravenous AMI toxicity. ILE infusion was compared with infusion of hypertonic sodium bicarbonate. The median time hypotension from to death was prolonged with bicarbonate therapy(Varney al., **2014**) but et neither treatments affected overall survival.

There were case reports of mixed amitriptyline and citalopram overdoses. In these cases, blood pressure and cardiac conduction times seemed to improve after lipid emulsion administration (Scholten et al., 2012; Nair et al., 2013).

Also, there were several case reports of administration of ILE as adjunctive therapy in treatment of AMT toxicity where the cardiovascular toxicity of AMT presented by wide QRS complex, hypotension and even cardiac arrest. These patients received ordinary lines the of treatment sodium including bicarbonate but. immediate improvement after ILE administration in the form of bolus dose followed by infusion had occurred (Harvey and Cave, 2012; Levine et al., 2012; Odigwe et al., 2016; Baylis, 2017).

In some other patients, the improvement was seen more gradually within an hour or longer time (**Carr et al., 2009; Eren et al., 2014**). However, Only one patient seemed not to have benefit from lipid emulsion at all (**Kiberd and Minor, 2012**).

Kasnavieh et al. (2013) in their randomized controlled trial where they evaluated the role of ILE with comparison to bicarbonate on cardiotoxicity and the complications of severe TCA toxicity. The authors founded that there was not any significant changes in outcomes regarding blood pressure, mortality and duration of hospitalization in patients receiving ILE.

As regard heart rate, the present study showed no significant changes as compared to toxicity values in all studied groups after iv bolus, iv infusions of the therapies and after 10 min of follow up.

In a case report of AMI overdose presented by ventricular tachycardia with wide QRS complex. The patient treated by traditional treatment with Na bicarbonate for 24 hours then start ILE for another 24 hours. On discharge, the patient had normal QRS complex but still had tachycardia (**Sabah et al.**, **2017**). In another case report of AMI overdose presented by wide complex tachycardia . Intravenous lipid emulsion reduced tachycardia after 39 hours (**Kiberd and Minor, 2012**).

The lipid emulsion therapy was recommended to be used as evidence based in TCA overdoses if other therapies failed while in SSRI toxicity the recommendations were neutral (Gosselin et al., 2016). This approach is supported by (Baylis, 2017) who consider lipid emulsion therapy in patients presenting with refractory cardiovascular collapse secondary to lipophilic drug toxicity with failure of the ordinary lines of treatment.

Most researchers attributed the role of ILE in the treatment of lipophilic drug toxicity to several mechanisms of action. The most widely accepted one, is "lipid sink" theory. This theory suggests that the rapid intravenous administration of lipid leads to movement of lipophilic drugs from the site of toxicity to bloodstream down the concentration gradient. Thus, the volume of distribution of a lipophilic drug was reduced with increasing its blood level leading to prevention of drug action in the target tissues (Harvey et al., 2009).

Harvey However. and Cave (2014) suggested that the lipid sink alone cannot explain the action of ILE therapy because of its inefficacy with lipophilic agents as β blockers. Besides the previous findings that was reported TCA blood level increased with decreasing its volume of distribution without any significant effect on hemodynamic parameters(Litonius et al., 2012; Perichon et al., 2013).

Others attributed the mechanism of ILE to increase the myocardial energy substrate delivery and the direct cardiotonic effect of ILE by which improving cardiac function (Weinberg, while. 2012) (Pennec et al.. 2010) reported the effect of ILE on calcium ion channels through the higher levels of long-chain fatty acids leading to increased the level of cardiomyocyte calcium and with positive inotropic effect improving the heart contractility.

Recently, **Partownavid et** al. (2012) attributed the cardioprotective action of the long-chain fatty acids in ILE to Ca^{2+} -homeostasis and rescue signaling pathways that regulate the the mitochondrial opening of permeability transition pore (mPTP). The Ca²⁺-homeostasis requires fatty acid metabolism leading to production of reactive oxygen species (ROS) by mitochondria which, in turn, the activates rescue pathways (Lou et al., 2014).

These direct ILE cardiac effects may be superior than the lipid sink theory as very high doses of lipid emulsion have caused a rise in arterial blood pressure, heart rate and carotid blood flow were reported in studies on rats, possibly through inotropic and lusitropic mechanisms (Fettiplace et al., 2014).

CONCLUSION

From the former results, it can be concluded that ILE is efficient as Na bicarbonate in reversing cardiovascular toxicity especially the reduction of MAP and QRS prolongation induced antidepressant agents bv besides. improving the pH recordings. While the concurrent use of Na bicarbonate + ILE showed better results than using ILE or Na bicarbonate alone indicating the effect of ILE, where it accelerated the improvement of MAP and ORS duration earlier in time during infusion.

Therefore, ILE may be used as a main line of treatment and also, can be used as an adjunctive therapy in treatment of combined AMT and citalopram induced cardiovascular toxicity in adult rats.

ACKNOWLEDGEMENT

Great thanks and gratefulness to Dr. Ola Nafea, Lecturer of Clinical toxicology, Zagazig University for her great statistical experience in this work.

Funding

The author(s) received no financial support for the research, authorship, and/or publication of this article.

REFERENCES

- Agarwala, R.; Ahmed, S.Z. and Wiegand, T.J. (2014): Prolonged use of intravenous lipid emulsion in a severe tricyclic antidepressant overdose. Journal of Medical Toxicology,10(2): 210–214.
- Al-Harbi, K.S. (2012): Treatmentresistant depression: therapeutic trends, challenges, and future

directions. Patient Prefer Adherence, 6:369–388.

- American Association of Suicidology, (2014): Depression and suicide risk. https://www.suicidology.org/portal s/14/.../depressionsuicide2014.pdf. (accessed15.01.17).
- Arora, N.P.; Berk, W.A.; Aaron, C.K.; et al.(2013): Usefulness of intravenous lipid emulsion for cardiac toxicity from cocaine overdose. American Journal of Cardiology, 111(3): 445–447.
- Baeck, S.K.; Lira, M.A.; Park, S.Y.; et al. (2000): Blood Concentrations of Amitriptyline and Its Metabolite in Rats after Acute Oral Administration of Amitriptyline. Journal of Analytical Toxicology, 24:271-274.
- Baldessarini, R.J. (2006): Drug therapy of depression and anxiety disorders. In: Brunton L.L., (Ed.) Goodman and Gilman's The Pharmacological Basis of Therapeutics. McGraw-Hill, New York, 11th ed. pp.429–461.
- Bania, T.C. and Chu, J. (2006): Hemodynamic effect of intralipid in amitriptyline toxicity. Academic Emergency Medicine, 13:177.
- Baylis, J. (2017): IV lipid emulsion for drug toxicity in the ED. Available at: https://canadiem.org/iv-lipidemulsion-for-drug-toxicity-in-theed/.(accssed on 02.02.17).
- Carr, D.; Boone, A.; Hoffman, R.S.; et al. (2009): Successful resuscitation of a carvedilol overdose using intravenous fat emulsion (IFE). Clinical Toxicology, 47:27.
- **Ciechanowicz, S. and Patil, V. (2012):** Lipid emulsion for local anesthetic systemic toxicity. Anesthesiology Research and Practice, 2012: 1-11.

- Citak, A.; Soysal, D.D.; Ucsel, R.; et al. (2002): Efficacy of long duration resuscitation and magnesium sulphate treatment in amitriptyline poisoning. European Journal of Emergency Medicine, 9:63-66.
- Eren, C.S.; Tasyurek, T. and Guneysel, O. (2014): Intralipid emulsion treatment as an antidote in lipophilic drug intoxications. American Journal of Emergency Medicine, 32:1103–1108.
- Fettiplace, M.R.; Akpa, B.S.; Ripper, R.; et al.(2014): Resuscitation with lipid emulsion: dose-dependent recovery from cardiac pharmacotoxicity requires a cardiotonic effect. Anesthesiology, 120(4): 915–925.
- Foxall, G.; Mccahon, R.; Lamb, J.; et al. (2007): Levobupivacaineinduced seizures and cardiovascular collapse treated with Intralipid. Anaesthesiology, 62(5):516-518.
- Gosselin, S.; Hoegberg, L.; Hoffman, R.; et al. (2016): Evidence-based recommendations on the use of intravenous lipid emulsion therapy in poisoning. Clinical Toxicology, 54(10):899-923.
- Grenha, J.; Garrido, A.; Brito, H.; et al. (2013): Serotonin syndrome after sertraline overdose in a child: a case report. Case Reports in Pediatrics, 2013:897-902. Available at

https://doi.org/doi: 10.1155/2013/8 97902.

- Harvey, M. and Cave, G. (2007): Intralipid Outperforms Sodium Bicarbonate in a Rabbit Model of Clomipramine Toxicity.Annals of Emergency Medicine, 49(2):178-185.
- Harvey, M. and Cave, G. (2012): Case report: successful lipid

Egypt J. Forensic Sci. Appli. Toxicol

resuscitation in multi-drug overdose with predominant tricyclic antidepressant toxidrome. International Journal of Emergency Medicine, 5:8.

- Harvey, M.G. and Cave, G. (2014): Lipid rescue: does the sink hold water? And other controversies. British Journal of Anaesthesiology, 112:622–625.
- Harvey, M.G.; Cave, G. and Hoggett,
 K. (2009): Correlation of plasma and peritoneal diasylate clomipramine concentration with hemodynamic recovery after intralipid infusion in rabbits. Academic Emergicine Medicine, 16:151–156.
- Heinonen, J.A. (2016): Intravenous lipid emulsion for treatment of local anaesthetic and tricyclic antidepressant toxicity. https://helda.helsinki.fi/bitstream/ha ndle/10138/.../intraven.pdf?.(access ed on12.01.17).
- Institute of Laboratory Animal (1996): **Resources.** Laboratory management: animal rodents. Institute of laboratory animal commission resources. on life sciences, national research council, national academy press. Washington, DC.
- Jamaty, C.; Bailey, B.; Larocque, A.; et al. (2010): Lipid emulsions in the treatment of acute poisoning: a systematic review of human and animal studies. Clinical Toxicology, 48:1–27.
- Kaplan, Y.C.; Hocaoglu, N.; Oransay, K.; et al. (2008): Effect of glucagon on amitriptylineinduced cardiovascular toxicity in rats. Human & Experimental Toxicology, 22: 321–325.
- Kasnavieh, F.H.; Kasnavier, M.H.; Noddoushan, S.J.; et al. (2013):

Intravenous lipid emulsion for the treatment of tricyclic antidepressant toxicity a randomized controlled trial. VIIth Mediterranean Emergency Medicine Congress 8–11 Sept 2013, Marseille, France.

- Kerr, G.W.; McGuffie, A.C. and Wilkie, S. (2001): Tricyclic antidepressant overdose: a review. Emergicine Medicine Journal, 18(4):236–241.
- Kiberd, M.B. and Minor, S.F. (2012): Lipid therapy for the treatment of a refractory amitriptyline overdose. Canadian Journal of Emergency Medicine, 14:193–197.
- Levine, M.; Brooks, D.E.; Franken, A.; et al. (2012): Delayed-onset seizure and cardiac arrest after amitriptyline overdose, treated with intravenous lipid emulsion therapy. Pediatrics, 130(2): e432–e438.
- Litonius, E.S.; Niiya, T.; Neuvonen, P.J.; et al. (2012): No antidotal effect of intravenous lipid emulsion in experimental amitriptyline intoxication despite significant entrapment of amitriptyline. Basic Clinical Pharmacology & Toxicology, 110(4): 378–383.
- Lou, P.H.; Lucchinetti, E.; Zheng, L.; et al. (2014): The mechanism of Intralipid[®]—mediated cardioprotection complex IV inhibition by the active metabolite, palmitoylcarnitine, generates reactive oxygen species and activates perfusion injury salvage kinases. PLoSOne, 9 (1): e87205.
- Lullmann-Rauch, R. and Nassberger, L. (1983): Citalopram-induced Generalized Lipidosis in Rats. Acta Pharmacologica et Toxicologica, 52(3):161-167.
- Mirrakhimov, A.E.; Ayach, T.; Barbaryan, A.; Talari, G.; Chadha, R. and Gray, A.

(2017):The Role of Sodium Bicarbonate in the Management of Some Toxic Ingestions. International Journal of Nephrology, 2017:1-8.

Moshiri, M.; Mohammadpour, A.H.; Vahabzadeh, M.; et al. (2014): Evaluating the effects and safety of intravenous lipid emulsion on haloperidol-induced neurotoxicity in rabbit. BioMedical Research International, 2014:1–9. Available at

http://dx.doi.org/10.1155/2014/949 262.

- Moshiri, M.; Vahabzadeh, M.; Etemad, L.; et al. (2013): Failure of Intravenous Lipid Emulsion to Reduce Diazinon-induced Acute Toxicity: a Pilot Study in Rats. Iran Journal of Pharmcological Research, 12:897–902.
- Muzyk, A.J.; Jakel, R.J. and Preud'homme, X. (2010): Serotonin syndrome after a massive overdose of controlled-release paroxetine. Psychosomatics, 51(5):437–42.
- Nair, A.; Paul, F.K. and Protopapas, M. (2013): Management of near fatal mixed tricyclic antidepressant and selective serotonin reuptake inhibitor overdose with Intralipid_ 20% emulsion. Anaesthesiology Intensive Care, 41:264–265.
- Odigwe, C.C.; Tariq, M.; Kotecha, T.; et al. (2016): Tricyclic antidepressant overdose treated with adjunctive lipid rescue and plasmapheresis. Proc. Bayl. Universoty Medical Center, 29(3): 284–287.
- Partownavid, P.; Umar, S.; Li, J.; et al.(2012) Fatty-acid oxidation and calcium homeostasis are involved in the rescue of bupivacaineinduced cardiotoxicity by lipid

emulsion in rats. Critical Care Medicine, 40(8): 2431–2437.

- Patocha, J.; Cabal, J.; Kuca, K.; et al. (2005): Oxime reactivation of acetylcholinesterase inhibited by toxic phosphorus esters: in vitro kinetics and thermodynamics. Journal of applied Biomedicine, 3: 91-99.
- Pennecn, J.P.; Guillouet, **M.**; Rannou, **F.**; al. (2010): et Hemodynamic effects of lipid emulsion after local anesthetic intoxication may be due to a direct effect of fatty acids on myocardial voltage-dependent calcium channels. Canadian Journal of Anesthesiology, 57(10): 947.
- **D**.; Turfus, Perichon, **S**.: Gerostamoulos, D.; et al. (2013): An assessment of the in vivo effects of intravenous lipid emulsion on blood drug concentration and haemodynamics following oroamitriptyline overdose. gastric Clinical Toxicology, 51(4):208-215.
- Purg, D.; Markota, A.; Grenc, D.; et al. (2016): Low-dose intravenous lipid emulsion for the treatment of severe quetiapine and citalopram poisoning. Arh. Hig. Rad.aToksikol, 67:164-166.
- Rampello, L.; Alvano, A.; Chiechio, S.; et al. (2004): Evaluation of the prophylactic efficacy of amitriptyline and citalopram, alone or in combination, in patients with comorbidity of depression, migraine, and tension-type headache. Neuropsychology, 50(4): 322-328.

- Rocha, A.; Marques, M.P.; Coelho, (2007): **E.B.**; et al. Enantioselective analysis of citalopram and demethylcitalopram in human and rat plasma by chiral LC-MS/MS: application to pharmacokinetics. Chirality. 19(10):793-801.
- Rothschild, L.; Bern, S.; Oswald, S.; et al. (2010): Intravenous lipid emulsion in clinical toxicology. Scand. Journal of Trauma, Resuscitation Emergency Medicine, 18:51.
- Sabah, K.M. N.; Chowdhury, A.W.; Islam, M.S.; et al. (2017): Amitriptyline-induced ventricular tachycardia: a case report. BMC Res Notes, 10:286.
- Scholten, H.J.; Nap, A.; Bouwman, R.A.; et al. (2012): Intralipid as antidote for tricyclic antidepressants and SSRIs: a case report. Anaesthesiology Intensive Care, 40(6):1076–1077.
- Tarabar, A.F.; Hoffman, R.S. and Nelson, L. (2008): Citalopram overdose: late presentation of torsades de pointes (TdP) with cardiac arrest. Journal of Medical Toxicology, 4:101–105.
- Tebbutt, S.; Harvey, M.; Nicholson, T.; et al. (2006): Intralipid prolongs survival in a rat model of verapamil toxicity. Academic Emergency Medicine, 13:134-139.
- Varney, S.M.; Bebarta, V.S.; Vargas, T.E.; et al. (2014): Intravenous Lipid Emulsion Therapy Does Not Improve Hypotension Compared to Sodium Bicarbonate for Tricyclic Antidepressant Toxicity: A Randomized, Controlled Pilot Study in a Swine Model.Academic Emergency Medicine, 21(11):1212-1219.

- Ward, M.P. and Irazoqui, P.P. (2010): Evolving refractory major depressive disorder diagnostic and treatment paradigms: toward closed-loop therapeutics. Front Neuroeng, 3:7.
- Weinberg, G.; Ripper, R.; Feinstein, D.L.; et al. (2003): Lipid emulsion infusion rescues dogs from bupivacaine induced cardiac toxicity. Regional. Anesthesia and Pain Medicine, 28(3):198-202.
- Weinberg, G.L. (2012): Lipid emulsion infusion: resuscitation for local anesthetic and other drug overdose. Anesthesiology, 117 (1): 180–187.
- Yurtlu, B.S.; Yurtlu, D.A.; Boztas, N.; et al. (2016): Intravenous lipid emulsion prolongs survival in rats intoxicated with digoxin. American Journal of Emergency Medicine, 34(6):1112-1116.

الملخص العربى دور المستحلب الدهنى الوريدى على تسمم القلب والاو عيه الدمويه الناتج عن الجرعات الزائدة لكلا من الأمتربتالين و السيتالوبرام على ذكور الجرذان البيضاء البالغه إيمان السيد حسن خيال' ،أروى احمد الشيخ'،أحمد السيد أحمد ١- قسم الطب الشرعى والسموم الإكلينيكيه، جامعه الزقازيق، مصر. ٢- قسم الفسيولوجى ، جامعه الزقازيق، مصر.

المقدمه: يعد التسمم بمضادات الاكتئاب ظاهر ه شائعه جدا بين مرضى الاكتئاب.

الهدف: تقييم دور المستحلب الدهنى الوريدى كعلاج اولى او علاج موازى لبيكربونات الصوديوم فى علاج تسمم القلب والاوعيه الدمويه الناتج عن اعطاء الجراذن جرعات زائدة متزامنه لمره واحدة من كلا من الأمتربتالين و السيتالوبرام.

المواد والطرق المستخدمة: تم تقسيم الجرذان بالتساوى بعد تعرضها للجر عات الزائده وظهور آثار التسمم عليها الى ثلاث مجموعات كالآتى: المجموعه الأولى: تم حقن الجرذان وريديا بجرعه ٢مل/كجم من بيكربونات الصوديوم دفعه واحدة ثم تبعها ٢٠,٠مل/كجم/ دقيقه بالضخ الوريدى، المجموعه الثاتيه: تم حقن الجرذان بالمستحلب الدهنى الوريدى ٢٠% بدايه بجرعه ٥, ٥مل/كجم كدفعه واحدة ثم تبعها ٢٠, مل/كجم/ دقيقه بالضخ الوريدى وتم زيادتها بالتدريج حتى ٢٠٤مل/كجم، المجموعه الثالثه : تم حقن الجرذان الصوديوم و المستحلب الدهنى الوريدى ٢٠% بدايه بجرعه ٥, ٥مل/كجم كدفعه واحدة ثم تبعها ٢٠, مل/كجم/ دقيقه بالضخ الصوديوم و المستحلب الدهنى الوريدى ٢٠% بدايه بجرعه ٦٠ ملركجم، المجموعه الثالثه : تم حقن الجرذان الصوديوم و المستحلب الدهنى الوريدى ٢٠ % بنفس الطريقه و الجرعات. تم إعطاء كلا من الجرذان بيكربونات الصوديوم و المستحلب الدهنى الوريدى ٢٠ % بنفس الطريقه و الجرعات. تم إعطاء كلا من الجرذان بيكربونات الصوديوم و معدل من الوريدى ٢٠ % بنفس الطريقه و الجرعات. تم إعطاء كلا من الجرذان بيكربونات الصوديوم و ملمستحلب الدهنى الوريدى ٢٠ % بنفس الطريقه و الجرعات. تم إعطاء كلا من الجرذان بيكربونات الصوديوم و المستحلب الدهنى الوريدى ٢٠ شف المن منفع المريات ما يعماء كلا من الجرذان فريد بونات الصوديوم والمستحلب الدهنى الوريدى ٢٠ المدة ٢٠ دقيقه. تم قياس كلا من ضغط الدم الشريانى و معدل ضربات التوريدي معمل رسم قلب كهربائى لكل جرذ خضع التجربه قبل وبعد التجربه كما تمت المتابعه على مدى فتره التجربه كلها. كما تم مقارنه درجه حموضه او قلويه الدم قبل وبعد التجربه.

النتائج: لوحظ تحسن ذو دلاله احصائيه في كلاً من قياسات ضغط الدم ورسم القلب الكهربائي بعد دفعه الحقن الوريدى الاولى، واثناء الضخ الوريدى لكلا من بيكربونات الصوديوم والمستحلب الدهنى الوريدى وبعد • ١ دقائق من انتهاء التجربه في كل المجموعات بينما لم تتغير قياسات معدل ضربات القلب اثناء التجربه لكل الجرذان، كما اظهرت نتائج قياس حموضه او قلويه الدم تحسن بالمقارنه بقبل العلاج. من ناحيه أخرى لم نجد اختلاف احصائي بين نتائج المجموعه الاولى والثانيه في كل القياسات (بيكربونات الصوديوم، والمستحلب الدهنى الوريدى) بينماوجد تحسن ملحوظ ذو دلاله احصائيه في نتائج المجموعه الثالثة (بيكربونات الصوديوم، والمستحلب الدهنى والمستحلب الدهنى الوريدى) عند مقارنته بنتائج المجموعة إلى السابقتين.

الاستنتاج: يمكن استخدام المستحلب الدهني الوريدي ٢٠ % كعلاج اولى كما يمكن استخدامه كعلاج مساعد مع بيكربونات الصوديوم في علاج الآثار المترتبه على التسمم بادويه الاكتئاب على القب والاوعيه الدمويه في الجرذان البالغه